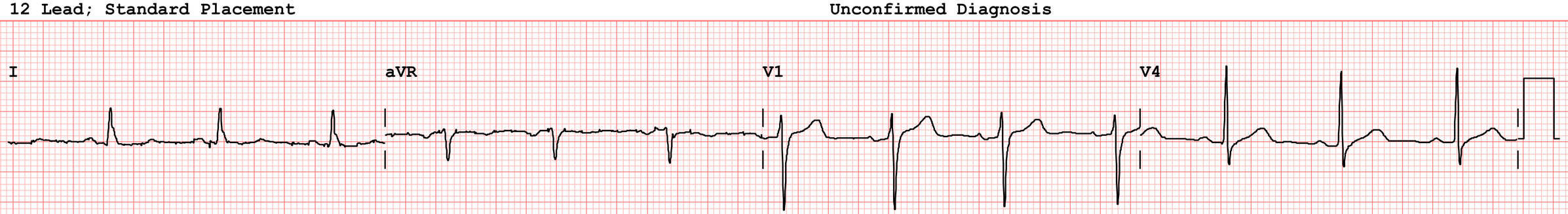
THALLAPALLY RAVINDER 16/05/2024 11:15:53

61 Years Male SRINIVASA HEART CENTRE,HNK,WGL.

Rate	81	. SINUS RHYTHM	normal P axis, V-rate 50- 99
RR	741	. ABNORMAL R-WAVE PROGRESSION, EARLY TRANSITION	QRS area>0 in V2
PR	150	. INFERIOR INFARCT, OLD	Q >35mS, II III aVF
QRSD	89	. MINIMAL ST ELEVATION, ANTERIOR LEADS	ST >0.10mV, V1-V4
QT	366		
QTcB	425		
QTcF	404		
--AXIS--			
P	43		
QRS	-7		
T	64		

- ABNORMAL ECG -

12 Lead; Standard Placement Unconfirmed Diagnosis



Device: Speed: 25 mm/sec Limb: 10 mm/mV Chest: 10.0 mm/mV F 60~ 0.15-150 Hz 100B CL P?